※矢印が黄色いだけな画像や色付きの心電図など、特にカラーである意味のない画像は掲載していません。



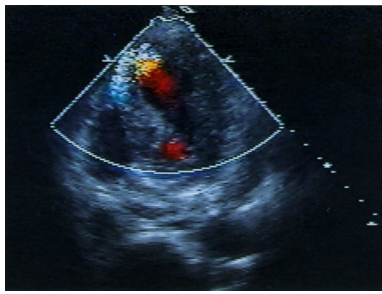

(p.86C)



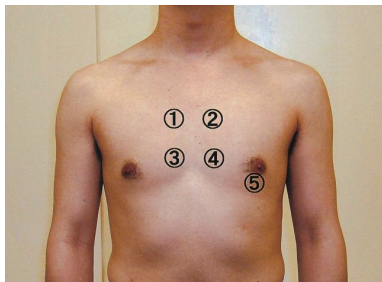

(p.104 上)



(p.104 下)



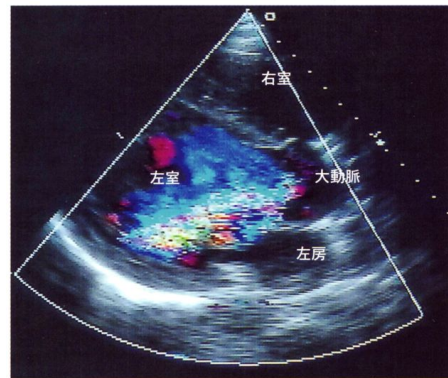

(p.112B)



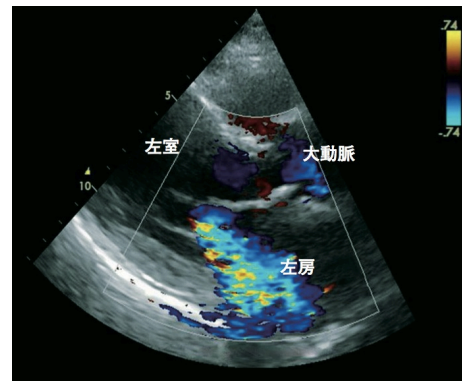

収縮期
(p.114B)



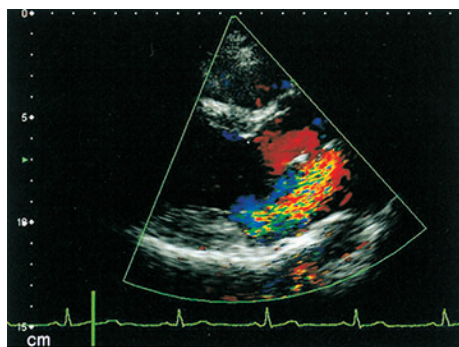

(p.108B)



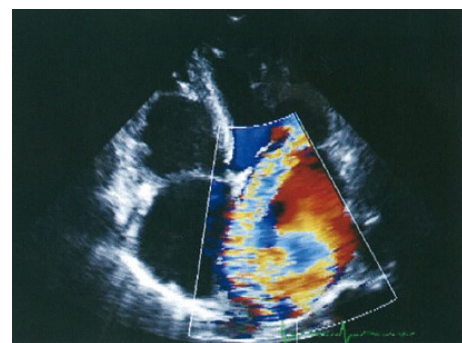

(p.115B)



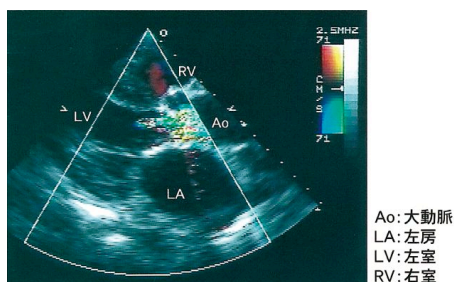

収縮期

(p.110B)

Ao: 大動脈
LA: 左房
LV: 左室
RV: 右室



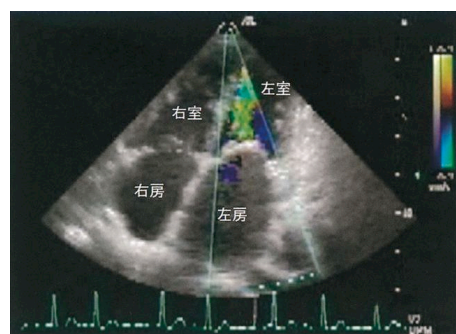

(p.116A)



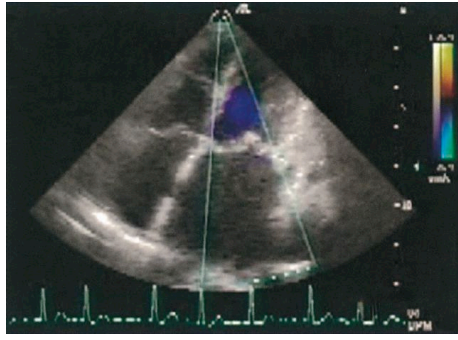

(p.116B)



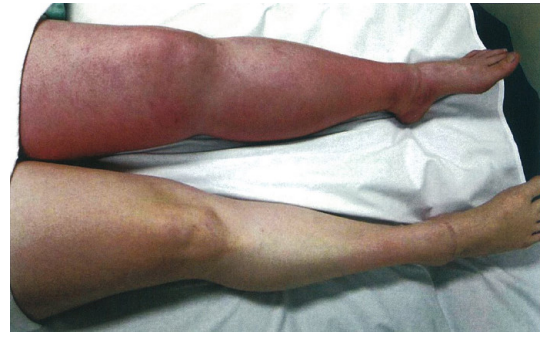

(p.158)



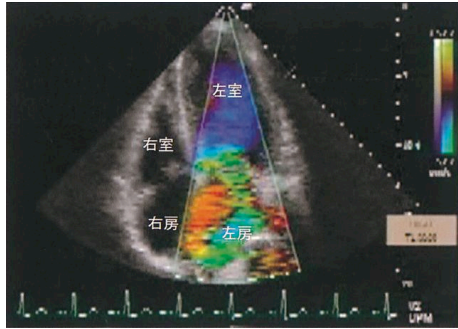

(p.122B)



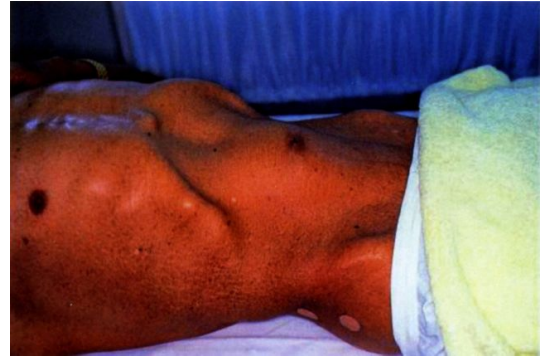

(p.169)



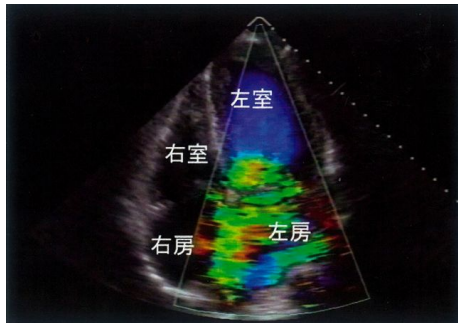

(p.134 下 B)

左室短軸断層像

運動負荷直後



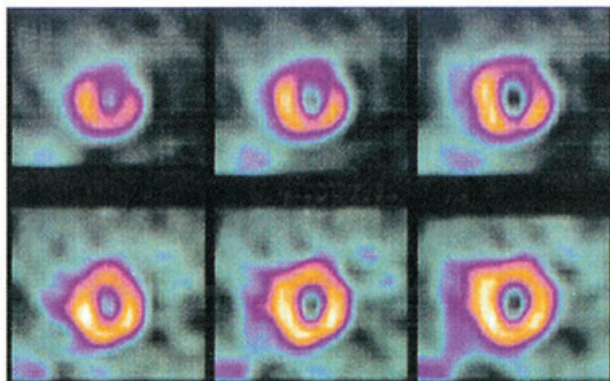

4 時間後 (安静時)

(p.94)